

Editorial

What are the Strategies for Controlling Hydatid Cysts in Developing Countries?

Dahat A. Hussein*Scientific Affairs Department, Smart Health Tower, Madam Mitterrand Street, Sulaymaniyah, Iraq*** Corresponding author: dahat.abdulla19@gmail.com (D. A. Hussein). Kalaken Street, House number 3/27, Sulaymaniyah, Iraq, Zip code 46001*

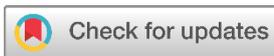

Received: January 1, 2024
Revised: January 10, 2024
Accepted: January 15, 2024
First Published: January 20, 2024

Copyright: © 2024 Hussein. This is an open access article distributed under the terms of the Creative Commons Attribution License (<https://creativecommons.org/licenses/by/4.0/>), which permits unrestricted use, distribution, and reproduction in any medium, provided the original author and source are credited.

Citation: Hussein DA. What are the Strategies for Controlling Hydatid Cysts in Developing Countries? Barw Medical Journal. 2024;2(2):1-2.
<https://doi.org/10.58742/bmj.v2i1.69>

Hydatid cysts (HC), caused by the tapeworm of the genus *Echinococcus*, pose a significant public health challenge in many developing countries. These cysts primarily affect livestock, such as sheep, cattle, and goats, but can also infect humans, the two most important forms in humans are cystic echinococcosis (hydatidosis) and alveolar echinococcosis, leading to serious health complications. Control measures for HC are crucial to lessen the impact on both human and animal health. This editorial explores the possible strategies for controlling HC in developing countries, focusing on prevention, surveillance, treatment, and community education [1,2].

Preventing HC in developing countries may require a multifaceted approach. One crucial aspect is controlling the transmission of *Echinococcus* eggs from infected animals to humans. This involves implementing measures such as deworming programs for livestock, proper disposal of infected animal carcasses, and promoting good hygiene practices among livestock handlers and population. Furthermore, community education plays a vital role in preventing HC. Educating individuals about the risks associated with handling infected animals, the importance of proper hand hygiene, and the benefits of cooking meat thoroughly can help reduce the transmission of the parasite [2].

Effective surveillance is essential for monitoring the prevalence of HC and identifying high-risk areas in developing countries. Surveillance systems should involve regular screening of both livestock and humans for *Echinococcus* infection. This can be achieved through the use of diagnostic tests such as serological assays and imaging techniques like ultrasound. Additionally, active surveillance programs can help detect outbreaks early and facilitate timely intervention measures. Collaborative efforts between government agencies, healthcare providers, and veterinary professionals are crucial for establishing robust surveillance systems in resource-limited settings [3, 4].

Treating HC in developing countries often presents challenges due to limited access to healthcare resources and diagnostic tools. However, prompt diagnosis and treatment are essential to prevent complications such as cyst rupture and dissemination. Surgical intervention remains the primary treatment option for HC, involving the removal of the cysts and surrounding tissue. In some cases, minimally invasive techniques such as puncture-aspiration-injection-re-aspiration (PAIR) may be used as an alternative to surgery, particularly in resource-limited settings. In addition to medical treatment, access to safe and effective anthelmintic drugs is crucial for controlling HC. Ensuring the availability of these medications and training healthcare providers in their appropriate use are essential components of treatment strategies in developing countries [5,6].

Educating communities about HC, their transmission, and prevention measures might play a significant role in sustainable control efforts. This can be achieved through various educational initiatives, including workshops, community outreach programs, and the distribution of educational materials. Furthermore, engaging with local community leaders and healthcare providers can facilitate the adoption of preventive measures within communities. Emphasizing the importance of early detection, timely treatment, and proper hygiene practices can empower individuals to take proactive steps in protecting themselves and their livestock from HC.

In conclusion, controlling HC in developing countries requires a comprehensive approach that addresses prevention, surveillance, treatment, and community education.

By implementing targeted interventions and fostering collaboration between government agencies, healthcare providers, community stakeholders, and the scientific community. However, extensive research and investigations in this regard are highly recommended.

Conflicts of interest: The author has no conflict of interest to disclose.

References

1. Salih AM, Kakamad FH, Mohammed SH, Baba HO, Mohammed KK, Ahmmad DR, et al. Presentation and management of hydatid cyst of the thigh: A systematic review of literature. *Int J Case Rep Images*. 2018; 9:1-9. [doi:10.100957Z01AS2018](https://doi.org/10.100957Z01AS2018)
2. Hegglin, D., Deplazes, P. Control of *Echinococcus multilocularis*: Strategies, feasibility and cost-benefit analyses. *International Journal for Parasitology*, 43(5), 327-337. [doi:10.1016/j.ijpara.2012.11.013](https://doi.org/10.1016/j.ijpara.2012.11.013)
3. Fadel, S.A., Asmar, K., Faraj, W., Mohammad Khalife, Maurice Haddad, Fadi El-Merhi. Clinical review of liver hydatid disease and its unusual presentations in developing countries. *Abdom Radiol* 44, 1331-1339 (2019). [doi:10.1007/s00261-018-1794-7](https://doi.org/10.1007/s00261-018-1794-7)
4. Abdullah, Ari M., Rashid, Rezheen J., Tahir, Soran H., Fattah, Fattah H., Hama, Jihad Ibrahim, Abdullah, Hiwa O. Et al. Diagnosis of a pulmonary hydatid cyst by fine needle aspiration: a case report with literature review. *Annals of Medicine & Surgery*. 2024; 86(1):552-555. [doi:10.1097/MS9.0000000000001526](https://doi.org/10.1097/MS9.0000000000001526)
5. Muhedin, S. S., Kakamad, F. H., Tahir, S. H., Baba, H. O., Salih, A. M., Qaradakhly, A. J., Et al. Hydatid cyst in the neck mimicking lymphangioma; a case report with a brief literature review. *Otolaryngology Case Reports*. 2022; 25:100476. [doi:10.1016/j.xocr.2022.100476](https://doi.org/10.1016/j.xocr.2022.100476)
6. Botezatu, C., Mastalier, B., Patrascu, T. Hepatic hydatid cyst – diagnose and treatment algorithm. *Journal of Medicine and Life*. 2018; 11(3), 203-209. [doi:10.25122/jml-2018-0045](https://doi.org/10.25122/jml-2018-0045)