

Systematic Review

A Comprehensive Study of Pericardial Hydatid Cyst: Systematic Review and Meta-Data Presentation

Hiwa O. Abdullah^{1,2}, Berun A. Abdalla^{1,2}, Dana H. Mohammed-Saeed^{1,3,4}, Soran H. Tahir^{1,3}, Fattah H. Fattah^{1,3}, Sabah Jalal Hasan¹, Hussein M. Hamasalih¹, Bnar J. Hama Amin¹, Abdulwahid M. Salih^{1,3}, Savo Sh. Noori⁵, Fahmi H. Kakamad^{1,2,3*}, Shvan H. Mohammed²

1. Smart Health Tower, Madam Mitterrand Street, Sulaimani, Kurdistan, Iraq
2. Kscien Organization, Hamdi St., Azadi Mall, Sulaimani, Kurdistan, Iraq
3. College of Medicine, University of Sulaimani, Madam Mitterrand Street, Sulaimani, Kurdistan, Iraq
4. Sulaimani Center for Heart Disease, François Mitterrand Street, Sulaimani, Kurdistan, Iraq
5. Ministry of Health, Sulaimani, Kurdistan, Iraq

* **Corresponding author:** fahmi.hussein@univsul.edu.iq (F.H. Kakamad). Doctor City, Building 11, Apartment 50, Zip code: 46001, Sulaimani, Iraq



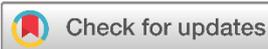

Keywords:
Cardiac Hydatidosis
Echinococcosis
Zoonosis
Cardiac Disease
Hydatid Cyst

Received: January 15, 2023
Revised: January 25, 2023
Accepted: February 7, 2023
First Published: February 17, 2023

Copyright: © 2023 Abdullah et al. This is an open access article distributed under the terms of the Creative Commons Attribution License (<https://creativecommons/licenses/by/4.0/>), which permits unrestricted use, distribution, and reproduction in any medium, provided the original author and source are credited.

Citation: Abdullah HO, Abdalla BA, Saeed DH, Tahir SH, Fattah FH, Hassan SJ, et al. A Comprehensive Study of Pericardial Hydatid Cyst; Systematic Review and Meta-Data Presentation Barw Medical Journal. 2023;1(1):14-23.
<https://doi.org/10.58742/bmj.v1i1.12>

Abstract

Introduction

Pericardial hydatid cysts constitute 7% of all cases of cardiac hydatidosis, yet their occurrence is often associated with several life-threatening complications. This study presents a systematic review of reported cases of pericardial hydatid cysts.

Methods

A systematic review of published studies on pericardial hydatid cysts was conducted. The included studies meeting the following criteria: (1) Confirmation of pericardium infection through diagnostic modalities, surgical findings, or histopathology; (2) Presentation of case details within the study; (3) Presence of cyst(s) originally located or adhered to the pericardium without rupture from adjacent cardiac structures or organs.

Results

In total, 106 studies met the inclusion criteria. The majority of cases (29.72%) were reported in Turkey, followed by India (18.24%). No gender predilection was observed, and patients' ages ranged from 5 to 80 years. The most common symptoms reported were chest pain (43%) and dyspnea (36%). Hydatid cysts were exclusively located in the pericardium in 56% of cases, while 44% involved multiple locations. Surgery was the preferred treatment choice (87.8%), with cystectomy (72.3%) being the primary technique for cyst removal. Only three cases (2%) experienced recurrences, with a significant correlation between recurrence and a history of hydatidosis. The mortality rate was 2.7%.

Conclusion

Pericardial hydatid disease is more prevalent in subtropical regions. The definitive treatment for pericardial hydatid cysts is primarily surgical, typically performed through a median sternotomy. A history of hydatidosis increases the likelihood of recurrence.

1. Introduction

Hydatidosis is a well-known zoonotic disease caused by the larval form of the tapeworm *Echinococcus granulosus*. Humans

typically serve as intermediate hosts for this parasite, becoming infected through direct contact with the primary hosts such as sheep, goats, cattle, dogs, and other canines, or by ingesting

contaminated food and water containing the parasite's eggs [1]. This disease poses a global threat as a parasitic infection, primarily afflicting areas dedicated to farming and domestic animal husbandry. It maintains endemic status across various geographical regions, including the Middle East, the Mediterranean, the Americas, South Africa, and Australia [2, 3]. Hydatid disease most commonly targets the liver, followed by the lungs. While cardiac hydatid cysts (HC) are a rare occurrence, they can still manifest with fatal consequences [4, 5]. The systemic circulation of HC larvae is believed to underlie the development of cardiac hydatid disease [6]. Diagnosis often presents challenges due to the multitude of clinical presentations and nonspecific symptoms [7]. The clinical manifestation of hydatidosis depends on the size and location of the cyst. At times, the disease remains silent or asymptomatic for several years, only becoming apparent when the cyst reaches a size that triggers compression and associated symptoms [5, 8, 9]. Nearly 90% of cardiac HC cases are asymptomatic, although some constitutional symptoms like dyspnea, atypical chest pain, and cough may be associated with them [2, 10]. Pericardial HC accounts for 7% of all cases of cardiac hydatid diseases, yet its occurrence is linked to several life-threatening complications, including arrhythmia, pericardial effusion, cardiac compression, and anaphylactic shock resulting from cyst rupture, among others [2, 11]. While the literature contains various reviews focusing on specific aspects of cardiac hydatid disease, there is a dearth of systematic reviews with comprehensive meta-data presentation [12, 13, 14].

This study aims to fill this gap by providing a systematic review and meta-data presentation of all reported studies concerning pericardial hydatid disease [1, 2, 4-11, 15-110]

2. Methods

2.1. Study design

The present systematic review adhered to the preferred reporting items for Systematic Reviews and Meta-Analyses (PRISMA) guidelines.

2.2. Data sources and search strategy

A systematic review of all the published studies of pericardial HC was conducted using Google scholar, PubMed/MEDLINE, Cochrane Library, Science Direct, CINAHL, Web of Science, and EMBASE databases. The keywords that were used in the search included: (pericardial OR pericardium OR epicardium OR epicardial OR heart OR cardiac) AND (hydatid OR echinococcoses OR echinococcosis OR echinococcal OR echinococcus).

2.3. Eligibility criteria

Studies of non-English-language and those unrelated to humans were directly excluded before or during the initial screening, respectively. All studies of cardiac HCs that had the following properties were included: 1) The pericardium infection had been confirmed by diagnostic modalities, surgical findings, or histopathology. 2) The case presentation was provided in the study. 3) The cyst(s) was originally located or adhered to the

pericardium and did not rupture into it from the other adjacent cardiac structures or organs. Studies had been published in predatory journals (inappropriately peer-reviewed) [111], and all those that were not compatible with the inclusion criteria were excluded.

2.4. Study selection and data extraction

The titles and abstracts of identified studies were initially screened before an intensive full-text screening for eligibility. Multiple data were recorded from the included studies such as study design, country of study, age, gender, resident, symptoms, medical history of HC, serology test, diagnosis, cyst's location, management, follow-up, and recurrence.

2.5. Statistical analyses

The data were initially used in qualitative synthesis and then quantitatively re-analyzed by the Chi-square test and Fisher T-test using Statistical Package for Social Sciences (SPSS) 25.0 software. The statistical level of significance was determined at 0.05.

3. Results

In total, 750 studies were obtained from the resources, 146 of which were directly removed before any screening due to duplication and non-English language. On the initial screening, the titles and abstracts of 321 studies did not match the inclusion criteria, and they were excluded. Overall, 283 studies underwent full-text screening and 119 of them were assessed for eligibility. Finally, 106 studies (148 cases) were compatible with the inclusion criteria (Figure 1). Out of the included studies, 93 (87.7%) were case reports, and the remaining (13, 12.3%) were case series (Table 1). Most of the cases (29.72%) were reported in Turkey, followed by India (18.24%), Spain (8.87%), and China (6.76%) (Table 2). There was no gender predilection and both genders were affected almost equally. The age of patients was distributed between 5 and 80 years old, with a mean of 38.36 years. Most of the cases (85.8%) were affected by the disease during the first to sixth decades of their lives (Table 3). The history of hydatid disease was positive in 17.6% of the affected cases (Table 4). The most commonly presented symptoms were chest pain (43%), dyspnea (36%), followed by cough (9%), and palpitation (9%) (Table 3). There were 24 cases in rural areas and three cases (2%) in urban areas. The residency of the remaining 117 cases was not reported.

Serology had been done for 88 cases (59.9%) and it was positive in 42%. Echocardiography was the most commonly used diagnostic imaging tool (62.8%), followed by computed tomography (CT) scan (52%), and chest X-ray (43.9%). HCs were only found in the pericardium in 56% of cases and multilocation in 44% (Table 5). Surgery was the treatment of choice (87.8%). The type of surgical approach was not defined in 41% of the cases. Median sternotomy (25.7%) and thoracotomy (19%) were the main surgical approaches in the remaining cases, and cystectomy (72.3%) was the major technique of cyst removal.

Conservative management was performed in 13 cases (8.8%). Five cases (3.4%) underwent no management, and three of them died before any intervention. Among those cases that had a follow-up, its period was mostly between 1 month and 1 year (19%). Albendazole was administered in 40.5% of the cases (Table 5). The total recurrence was 3 cases (2%), and two of them (66.66%) had been managed with only conservative treatment. The third recurrent case had not been administered albendazole during the follow-up period after surgical intervention. There was a significant correlation between recurrence and the history of HC disease (P-value <0.05).

However, there was no correlation between recurrence and location of the cysts (P-value > 0.05) (Table 4). The mortality rate pre/post-intervention was 2.7% (Table 5).

4. Discussion

Since Hippocrates' time, hydatid disease has been known as a parasitic infection, and it has remained endemic in many geographical regions like the Middle East, Asia, Africa, Australia, America, and southern Europe [18,41,67]. This

disease most commonly occurs in countries that have large numbers of livestock farming areas. However, it has recently become a serious global health problem due to immigration and increasing travel [17]. Hydatidosis was thought to be only caused by the larval stage of *Echinococcus granulosus*, but it has lately been reported that a mixture of five species with ten distinct genotypes (G1-G10), including two bovid strains (G3/G5), two pig strains (G7 and G9), two sheep strains (G1 and G2), two Cervidae strains (G8 and G10), a horse strain (G4), and a camel strain (G6) can cause this disease. The main five species are *E. oligarthrus* (G5), *E. equinus* (G4), *E. granulosus sensu stricto* (G1-G3), *E. canadensis* (G6-G10), and *E. felidis*. Among these species, *E. granulosus sensu stricto*, *E. granulosus sensu lato*, and *E. canadensis* are more frequent in humans [17].

Cardiac HC is a very rare form of echinococcosis, comprising about 0.5% to 2% of all cases, and it was first described in 1836. The incidence of cardiac HC has been reported by a study to be 0.1% in 577 cases of hydatid disease [17,85]. For the migration of echinococcus larvae to the heart, several pathways have been proposed: coronary circulation, thoracic duct, the superior-inferior vena cavae, intestinal lymphatics, pulmonary veins, and hemorrhoidal veins. The common sites of the heart to be affected

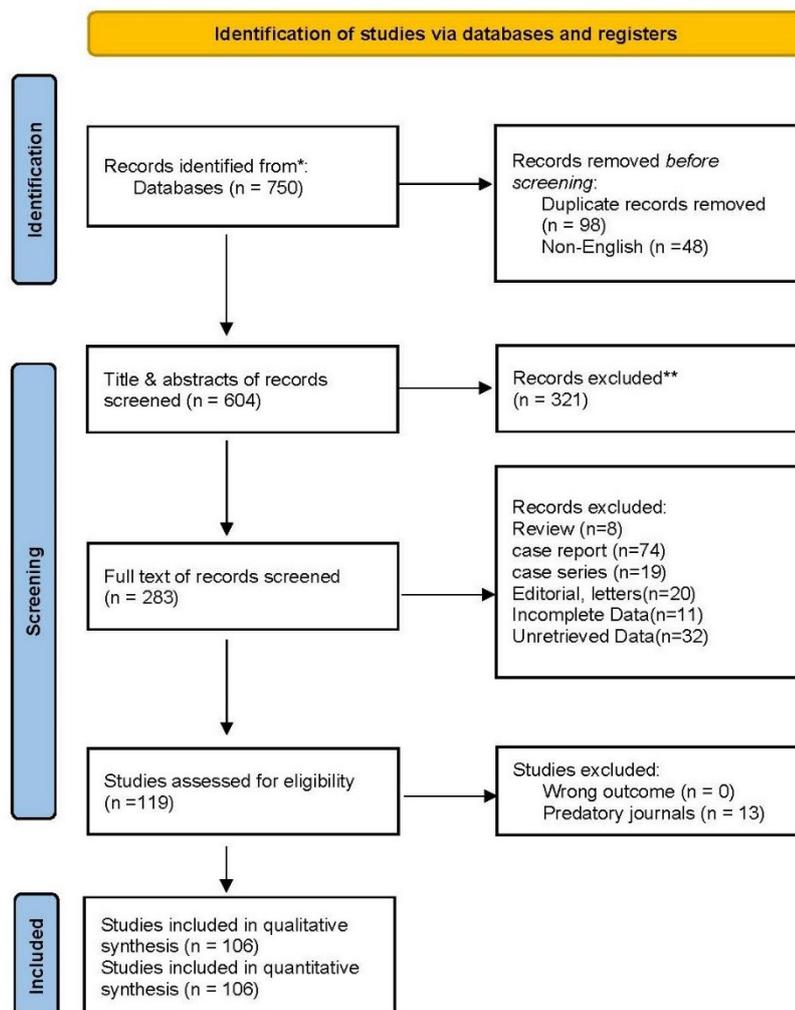

Figure 1. Study selection PRISMA flow chart.

Table 1. The characteristics of the included studies

First Author	Study design	No. of included case(s)	First Author	Study design	No. of included case(s)	First Author	Study design	No. of included cases	Reference
Goksel ¹	*	1	Erol ⁴¹	*	1	Mughal ⁷⁷	*	1	77
Charfeddine ²	*	1	Exadactylos ⁴²	*	1	Naoui ⁷⁸	*	1	78
Bogdanovic ⁴	*	1	Feng ⁴³	**	8	Narin ⁷⁹	*	1	79
Ghareep ⁵	*	1	Fertin ⁴⁴	*	1	Nasri ⁸⁰	*	1	80
Shakil ⁶	*	1	Franquet ⁴⁵	*	1	Nawaiseh ⁸¹	*	1	81
Bakirci ⁷	*	1	Fortunato ⁴⁶	*	1	Nemes ⁸²	*	1	82
Dwivedi ⁸	*	1	Geber ⁴⁷	*	1	Noah ⁸³	*	1	83
Gormus ⁹	*	1	Girit ⁴⁸	*	1	Oliver ⁸⁴	**	3	84
Kothari ¹⁰	*	1	Gibson ⁴⁹	*	1	Oneri ⁸⁵	*	1	85
Salati ¹¹	**	11	Gomez ⁵⁰	**	2	Onursal ⁸⁶	**	5	86
Abou-Bekr ¹⁵	*	1	Guha ⁵¹	*	1	Oraha ⁸⁷	**	1	87
Akkus ¹⁶	*	1	Gurlek ⁵²	*	1	Ozates ⁸⁸	*	1	88
Akpinar ¹⁷	*	1	Hammel ⁵³	*	1	Panayotov ⁸⁹	*	1	89
Alloubi ¹⁸	*	1	Herrero ⁵⁴	*	1	Papo ⁹⁰	**	7	90
Allouch ¹⁹	*	1	Heye ⁵⁵	*	1	Parihar ⁹¹	*	1	91
Alonso ²⁰	*	1	Ileri ⁵⁶	*	1	Ramakrishnan ⁹²	*	1	92
Antonovic ²¹	*	1	Ilyas ⁵⁷	*	1	Rey ⁹³	**	1	93
Atilgan ²²	*	1	Inzirillo ⁵⁸	*	1	Sachdeva ⁹⁴	*	1	94
Barbetseas ²³	*	1	Jamil ⁵⁹	*	1	Sakarya ⁹⁵	*	1	95
Behzadnia ²⁴	*	1	Karadede ⁶⁰	*	1	Salih ⁹⁶	*	3	96
Bennis ²⁵	*	1	Karangelis ⁶¹	*	1	Sahin ⁹⁷	*	1	97
Bernardo ²⁶	*	1	Kardaras ⁶²	**	1	Simonsen ⁹⁸	*	1	98
Blanco ²⁷	*	1	Kocogullan ⁶³	*	1	Singhal ⁹⁹	*	1	99
Boussaadani ²⁸	*	1	Kosar ⁶⁴	*	1	Tellez ¹⁰⁰	*	2	100
Bzikha ²⁹	*	1	Kosecik ⁶⁵	*	1	Thapaliya ¹⁰¹	*	1	101
Cakici ³⁰	*	1	Kotoulas ⁶⁶	*	1	Tükek ¹⁰²	*	1	102
Cakir ³¹	*	1	Kumar ⁶⁷	*	1	Tufekcioglu ¹⁰³	**	7	103
Ceyran ³²	*	1	Kumar ⁶⁸	*	1	Uygun ¹⁰⁴	*	1	104
Cheng ³³	*	1	Lahiri ⁶⁹	*	1	Vural ¹⁰⁵	*	1	105
Cimpoesu ³⁴	*	1	Maffeis ⁷⁰	*	1	Vurdem ¹⁰⁶	*	1	106
Dasbaksi ³⁵	*	1	Marci ⁷¹	*	1	Wadhawa ¹⁰⁷	**	2	107
Delgado ³⁶	*	1	Marouf ⁷²	*	1	Ward ¹⁰⁸	*	1	108
Deutsch ³⁷	*	1	Menendez ⁷³	**	1	Yaliniz ¹⁰⁹	**	2	109
Dodek ³⁸	*	1	Mestres ⁷⁴	*	1	Yimamu ¹¹⁰	*	1	110
Dogra ³⁹	*	2	Moorthy ⁷⁵	*	1				
Elbeyli ⁴⁰	*	1	Mouhsine ⁷⁶	*	1				

Study design: * Case report, ** Case series

by HCs include the ventricles (70%), the pericardium (7%), the pulmonary artery (6%), the left atrium (6%), and the interventricular septum (4%). The left ventricle is the most common site of cardiac HCs owing to the rich blood supply and its thickness. An HC usually grows in the direction of the weaker side of the ventricular wall [2].

Pericardial HC is a rare type of cardiac hydatidosis. There are two possibilities for its involvement; the first is known as

hematogenous spread; the pericardium can be affected directly by the artery that supplies it. The second possibility is either due to cardiac HC perforation in the pericardial cavity or rupturing an HC that affected other visceral and neighboring organs in the pericardial cavity. The first possibility has been reported to be rarer than the second one [2,85]. Moreover, several studies have found that cardiac hydatid disease is frequently associated with hepatic or pulmonary HCs, with pericardial involvement occurring most commonly in multifocal cardiac hydatidosis. A

Table 2. The distribution of the reported cases among countries

Country	No. of cases	Percentage %
Turkey	44	29.72%
India	27	18.24%
Spain	13	8.78%
China	10	6.76%
Morocco	8	5.40%
Serbia	8	5.40%
Greece	5	3.38%
US	4	2.70%
Iraq	3	2%
Brazil	2	1.35%
Egypt	2	1.35%
Germany	2	1.35%
Italy	2	1.35%
Pakistan	2	1.35%
Tunisia	2	1.35%
Algeria	1	0.68%
Argentina	1	0.68%
Australia	1	0.68%
Belgium	1	0.68%
Bulgaria	1	0.68%
Denmark	1	0.68%
France	1	0.68%
Iran	1	0.68%
Jordan	1	0.68%
Libya	1	0.68%
Qatar	1	0.68%
Romania	1	0.68%
Saudi Arabia	1	0.68%
Unknown	1	0.68%
Total	148	100 %

solitary pericardial HC has been reported as a rare phenomenon. [10,41,51]. In this systematic review, an intensive review was conducted of all the studies of pericardial HCs. The results revealed that Turkey is the most susceptible country to the occurrence of pericardial hydatidosis in which most of the reported cases (29.72%) belonged to this country. Following Turkey, India, Spain, and China were among the first countries that reported a high incidence of this disease. Although five species with ten genotypes have been proposed to cause echinococcosis, among all of the studies that were reviewed in this systematic review, none of them identified a different species than *E. granulosus*. In contrast to the previous studies that mentioned the occurrence of cardiac HC mostly in combination with lung and liver HCs, only 44% of the cases in this study were concomitant with other locations' HCs. Meanwhile, the findings of this review disagree with the assumption that regarded solitary pericardial HC as a rare entity, in which 56% of reviewed cases were solitary infections. In addition, these findings support the hematogenous spread and

cardiac HC perforation in the pericardial cavity as the major causes of pericardial hydatidosis rather than the rupturing of HCs of other locations into the pericardium.

A cardiac HC grows gradually and may remain asymptomatic for years until it reaches a size that can compress and invade the surrounding and neighboring structures [66]. The symptoms are generally related to the location and size of the cyst, compression, age, and the involvement of the surrounding structures. The presentation of a pericardial HC can be varied, from asymptomatic to sudden death. The most frequent symptoms include dyspnea, palpitation, angina, and chest pain owing to pericardial stretch. Many patients can be asymptomatic with only intermittent fever or weakness. Perilous conditions can arise due to cyst growth, such as arrhythmia, circulatory collapse, heart failure, cardiac tamponade, and anaphylactic shock [4,15,20,24]. In this study, the major symptoms were chest pain (43%) and dyspnea (36%). Furthermore, 3.4% of the cases experienced an anaphylactic reaction.

Raising awareness for timely diagnosis of cardiac HCs is crucial, as a delay in diagnosis could lead to fatal consequences [4,15,26]. Several serological tests have been reported for the diagnosis of HC, but there are a lot of controversies about the accuracy of these tests. Some studies support them as having a high degree of specificity [17,20,27,41]. On the other hand, many other studies have found that serologic tests can produce a false-negative result and their sensitivity is not enough to confirm the pericardial HC [4,15,24,25,38,51]. It has been reported that the diagnosis of pericardial HC mainly depends on the imaging modalities. Transthoracic echocardiography (TTE) is the major imaging tool to diagnose pericardial masses because of its high sensitivity, simplicity, and noninvasiveness [4,25,27,28,53]. Other imaging techniques like computed tomography (CT) and magnetic resonance imaging (MRI) are useful in the diagnosis of myocardial and pericardial HCs [16]. The CT scan has good properties in the detection of cardiac localization and multiorgan involvement. Besides, MRI is much more reliable for localization and visualization [15,29,53]. The TTE can often be inaccurate in expressing the relationship of the cyst with the cardiac chambers and surrounding structures. Therefore, CT and MRI would be sufficient to determine this feature and also to differentiate solid tumors like fibromas and myxomas from any cystic mass and intracavitary thrombosis [4]. Angiocardiography is another diagnostic technique that has been mentioned to diagnose cardiac masses and provide proper information about the nature and location of a suspicious mass. Cardiovascular neoplasms, pericardial cysts, mediastinal tumors, and ventricular aneurysms can all be distinguished using this technique [21]. Despite all of these, TTE remains the first-choice diagnostic tool for cardiac hydatid disease [17,20,27,41]. Regarding the findings of this systematic review, a serology test had been performed in 59.5% of the studies, and it was positive in 42% of the cases. Although this study could not statistically confirm the exact role of serology in the detection of pericardial HC, based on the data presented, we suggest that serology cannot be depended on alone in the diagnosis of cardiac HC. Concerning the imaging modalities, echocardiography was the most commonly used tool (62.8%), followed by a CT scan (52%).

Table 3. The baseline characteristics of the patients

Variables	Frequency/ Percentage
Demographics	
Gender	
Male	75 (50.7%)
Female	72 (48.6%)
Non-Identified	1 (0.7%)
Patients' age (Years)	
5-10	3 (2%)
12-20	22 (15%)
21-30	30 (20.3%)
32-39	31 (21%)
41-49	24 (16%)
51-60	20 (13.5%)
61-70	11 (7.4%)
71-80	5 (3.4%)
>80	1 (0.7%)
Unknown	1 (0.7%)
Mean age	38.36
Clinical presentations	
Chest pain	64 (43%)
Dyspnea	53 (36%)
Asymptomatic	14 (10%)
Cough	13(9%)
Palpitation	13 (9%)
Fever	12 (8%)
Syncope/Seizures	8 (5.4%)
Anaphylactic Reaction	5 (3.4%)
Fatigue	5 (3.4%)
History of hydatid cyst	
Cardiac Hydatid cyst (Intra/pericardial)	9 (34.6%)
Liver Hydatid cyst	5 (19.2%)
Lung Hydatid cyst	4 (15.4%)
Mediastinal Hydatid cyst	4 (15.4%)
Lung and liver Hydatid cyst (Combination)	2 (7.7%)
Intracerebral hydatid cyst	1 (3.85%)
Systemic Hydatidosis	1 (3.85%)

The management of cardiac and pericardial HCs is generally divided into surgical intervention and medication. Surgical intervention usually includes a median sternotomy with a cardiopulmonary bypass. Further dissection should be done to reach the location of the cyst to do puncture, enucleation, and aspiration using hypertonic saline solution. Resection is regarded as an important technique to prevent a recurrence, and if required, pericardiectomy is supposed to be done carefully to avoid injury to the phrenic nerves [15,24,28,]. Abou-Bakir et al., and some other studies revealed that using medical treatment such as albendazole following surgical intervention can lead to a better outcome and lessen the risk of recurrence [15,101, 110]. Endoscopic surgery is a minimally invasive technique, but due

Table 4. The correlation of hydatidosis history and cyst location with recurrence

Variables	Recurrence		P-value	
	Yes	No		
History of Hydatidosis	Yes	3 (100%)	23 (15.9%)	0.005
	No	0 (0%)	122 (84.1%)	
Location of cyst	Only pericardium	2 (2.4%)	81 (97.6%)	0.59
	Multi-location	1 (1.5%)	64 (98.5%)	

to the risk of anaphylactic shock, few surgeons may perform this approach. However, it has been reported that laparoscopic surgeries had satisfactory outcomes in treating hydatid disease of abdominal organs like the liver and omentum. Concerning this vision, Akkus et al., managed a case of pericardial HC using video-assisted thoracoscopic surgery (VATS) and the outcome was content. They proposed that this technique may be associated with incomplete cyst removal and recurrence. Therefore, determining the accuracy and safety of this technique in the management of pericardial HC requires further investigations and studies with large sample sizes. Furthermore, it may be challenging for surgeons to use endoscopic techniques at a time of active heart beating. The drawback of these techniques is that they can only be used whenever there is a single unruptured cyst without the involvement of other structures like the myocardium, great arterial, or venous systems [16]. Some studies have managed their cases with only medication (albendazole) without surgical intervention, and they reported acceptable outcomes [7,26,34,41]. Surgery has been reported as the definitive treatment of cardiac HC due to life-threatening complications, and postoperative medication such as albendazole and mebendazole has been suggested to prevent recurrence [2,17,29]. A follow-up of two years with medical therapy has been recommended [51]. In the present review, the major treatment was surgical intervention in most of the cases (87.8%). The surgical approaches were commonly median sternotomy (25.7%) and thoracotomy (19%). Cystectomy was the major technique of cyst removal (72.3%), while pericardiectomy was conducted in only 6 cases (4%). Thirteen cases (8.8%) had been managed with conservative treatment, and recurrence occurred in two of them. For this reason, this study recommends surgical intervention over conservative treatment. The results of this review statistically revealed a significant correlation between the history of hydatidosis with the recurrence, and this indicates that any case of the previous HC must be under intensive follow-up due to this risk. In addition, the recurrence was uncorrelated to the HC location. The follow-up period was mostly ranged from one month to one year. In total, the mortality rate was 2.7%, and three of them died prior to any intervention.

Table 5. Diagnostic modalities and management outcomes.

Variables	Frequency/ Percentage
Diagnostic modalities	
Serology	
Positive	62 (42%)
Negative	26 (17.5%)
Unavailable	60 (40.5%)
Echocardiography	93 (62.8%)
Computed Tomography (CT) scan	77 (52%)
Chest X-ray	65 (43.9%)
Magnetic resonance imaging (MRI)	45 (30.4%)
Angiography	5(3.38%)
Ultrasound	3 (2%)
Fluoroscopy	1(0.7%)
Ventriculography	1(0.7%)
Location of the Hydatid cyst(s)	
Pericardium	83 (56%)
Multiple location	65 (44%)
2	40 (61.5%)
Pericardium + Ventricle	15 (23.07 %)
Pericardium + Myocardium	11 (16.92%)
Pericardium + liver	8 (12.3%)
Pericardium + Mediastinum	4 (6.15%)
Pericardium + Retrocardiac	1 (1.538%)
Pericardium + lung	1 (1.538%)
3	19 (29.23 %)
Pericardium +Liver/ Ventricle	4 (6.15%)
Pericardium +Lung/Liver	3 (4.62%)
Pericardium +Ventricle/Atrium	3 (4.62%)
Pericardium	3 (4.62%)
+Myocardium/Ventricle	3 (4.62%)
Pericardium +Myocardium/Lung	3 (4.62%)
Pericardium +Lung/Ventricle	2 (3.07%)
Pericardium +Myocardium/ Liver	1 (1.538%)
4	4 (6.2 %)
Pericardium +Lung/Liver/Breast	1 (1.538%)
Pericardium	1 (1.538%)
+Liver/Ventricle/Atrium	1 (1.538%)
Pericardium	1 (1.538%)
+Lung/Myocardium/Ventricle	1 (1.538%)
Pericardium	1 (1.538%)
+Ventricle/Atrium/Mitral leaflet	1 (1.538%)
5	2 (3.07%)
Pericardium	1 (1.538%)
+Liver/Kidney/Atrium/ Intraperitoneal	1 (1.538%)
Pericardium+Liver/Myocardium/ Ventricle/Atrium	1 (1.538%)
Management	
Surgery (Undefined type)	61 (41%)
Median Sternotomy	38 (25.7%)
Thoracotomy	28 (19%)
Conservative	13 (8.8%)
None	5 (3.4%)

Video-assisted thoracoscopic surgery (VATS)	1 (0.7%)
Thoracoabdominal approach	1 (0.7%)
Transdiaphragmatic approach	1 (0.7%)
Major technique of cyst removal	
Cystectomy	107 (72.3%)
Unknown	17 (11.5%)
Conservative + None	18 (12.2%)
Pericardiectomy	6 (4%)
Follow up	
Less than one month	6 (4%)
1 month - 1 years	28 (19%)
>1 year - 2 years	15 (10.1%)
> 2 years - 3 years	16 (10.8%)
4 years - 6 years	4 (2.7%)
7 years - 10 years	5 (3.4%)
> 10 years	2 (1.4%)
Unknown	72 (48.6%)
Medication (During the six months of follow up)	
Albendazole	60 (40.5%)
Mebendazole	2 (1.4%)
None	86 (58.1%)
Mortality and Causes	
Four cases died	(2.7%)
Heart Failure	1 (25%)
Staphylococcus Sepsis Infection	1 (25%)
Anaphylactic shock	1 (25%)
Unknown	1 (25%)

5. Conclusion

Pericardial HC is more common in subtropical regions. The major diagnostic modality of this disease is echocardiography, and serological tests cannot be relied on alone. The definitive treatment of a pericardial HC is surgery, mainly through a median sternotomy. A history of hydatidosis increases the likelihood of recurrence, and an extensive follow-up is required.

Declarations

Conflicts of interest: The author(s) have no conflicts of interest to disclose.

Ethical approval: Not applicable, as systematic reviews do not require ethical approval.

Patient consent (participation and publication): Not applicable.

Funding: The present study received no financial support.

Acknowledgements: None to be declared.

Authors' contributions: HOA, BAA and DHM participated in data collection; FHK designed the study; HOA performed the data analysis; SHT, FHF, and SJH participated in preparing the manuscript; HMM, BJHA, SHM and SSN critically revised the

manuscript; FHK and AMS confirmed the authenticity of the data; all authors approved the final version of the manuscript.

Data availability statement: Not applicable.

References

- Göksel OS, Tanju S, Surmen B, El H, Tireli E, Dayioglu E. Recurrent Apical Cardiac hydatid cyst Presenting with Angina. *Acta Chirurgica Belgica*. 2008;108(6):783-5. Available from: [doi:10.1080/00015458.2008.11680341](https://doi.org/10.1080/00015458.2008.11680341)
- Charfeddine S, Mallek S, Gueldiche M, Triki F, Jmaà HB, Frikha I, et al. A huge cardiac hydatid cyst: An unusual cause of chest pain revealing multivisceral hydatidosis in a young woman. *Journal of the Saudi Heart Association*. 2015;27(4):286-91. Available from: [doi:10.1016/j.jsha.2015.04.003](https://doi.org/10.1016/j.jsha.2015.04.003)
- Salih AM, Kakamad FH, Rauf GM. Isolated hydatid cyst of the diaphragm, a case report. *International journal of surgery case reports*. 2016; 29(1):130-2. Available from: [doi:10.1016/j.ijscr.2016.10.071](https://doi.org/10.1016/j.ijscr.2016.10.071)
- Bogdanovic A, Radojkovic M, Tomasevic RJ, Pesic I, Petkovic TR, Kovacevic P, et al. Presentation of pericardial hydatid cyst as acute cardiac tamponade. *Asian Journal of Surgery*. 2017;40(2):175-7. Available from: [doi:10.1016/j.asjsur.2013.10.001](https://doi.org/10.1016/j.asjsur.2013.10.001)
- Ghareep AN, Helmy A, Francis W. Asymptomatic isolated hydatid pericardial cyst: Important item in the differential diagnosis list (To be kept in mind). *The Egyptian Journal of Radiology and Nuclear Medicine*. 2017;48(4):865-7. Available from: [doi:10.1016/j.ejrm.2017.07.011](https://doi.org/10.1016/j.ejrm.2017.07.011)
- Shakil U, Rehman AU, Shahid R. Isolated cardiac hydatid cyst. *J Coll Physicians Surg Pak*. 2015; 25(5):374-5. Not available.
- Bakirci EM, Kalkan K, Duman H, Tanboga IH, Degirmenci H. Pan Cardiac hydatid cyst. *Journal of the American College of Cardiology*. 2013;62(18S2):C161-2. Available from: [doi:10.1016/j.jacc.2013.08.474](https://doi.org/10.1016/j.jacc.2013.08.474)
- Dwivedi AN, Gupta S, Bhatia L, Tripathi S. Isolated pericardial hydatid cyst: anatomical details on 64 slice multidetector CT scanner. *Case Reports*. 2012;2012(1):1-2. Available from: [doi:10.1136/bcr-2012-006595](https://doi.org/10.1136/bcr-2012-006595)
- Gormus N, Durgut K, Ozergin U, Solak H. Suppurated mediastinal and cardiac echinococcosis: report of a case. *Surgery today*. 2005;35(8):668-70. Available from: [doi:10.1007/s00595-002-2979-8](https://doi.org/10.1007/s00595-002-2979-8)
- Kothari J, Lakhia K, Solanki P, Bansal S, Boraniya H, Pandya H, et al. Invasive pericardial hydatid cyst: Excision of multiple huge cysts. *Journal of the Saudi Heart Association*. 2017;29(1):53-6. Available from: [doi:10.1016/j.jsha.2016.06.005](https://doi.org/10.1016/j.jsha.2016.06.005)
- Salati SA, Dar AM, Khan AB, Bhat MA, Ahangar AG. Isolated pericardial hydatid cyst. *J Surg Pak*. 2008;13(4):167-9. *doi:N/A*
- Abhishek V, Avinash V. Cardiac hydatid disease: literature review. *Asian Cardiovascular and Thoracic Annals*. 2012;20(6):747-50. Available from: [doi:10.1177/0218492312460774](https://doi.org/10.1177/0218492312460774)
- Dursun M, Terzibasoglu E, Yilmaz R, Cekrezi B, Olgar S, Nisli K, et al. Cardiac hydatid disease: CT and MRI findings. *American Journal of Roentgenology*. 2008;190(1):226-32. Available from: [doi:10.2214/AJR.07.203](https://doi.org/10.2214/AJR.07.203)
- Kahlfuß S, Flieger RR, Roepke TK, Yilmaz K. Diagnosis and treatment of cardiac echinococcosis. *Heart*. 2016;102(17):1348-53. Available from: [doi:10.1136/heartjnl-2016-309350](https://doi.org/10.1136/heartjnl-2016-309350)
- Abou-Bekr B, Riffi O. Pericardial, pulmonary and hepatic hydatid cyst. *Journal of Pediatric Surgery Case Reports*. 2022;78(1):102207. Available from: [doi:10.1016/j.epsc.2022.102207](https://doi.org/10.1016/j.epsc.2022.102207)
- Akkuş M, Kaya M, Satilmişoğlu MH, Utkusavaş A. Video-assisted thoracoscopic surgery for the treatment of pericardial hydatid cyst. *Acta Chirurgica Belgica*. 2020;120(3):190-2. Available from: [doi:10.1080/00015458.2018.1523299](https://doi.org/10.1080/00015458.2018.1523299)
- Akpinar I, Tekeli S, Sen T, Sen N, Basar N, Cagli KE, et al. Extremely rare cardiac involvement: recurrent pericardial hydatid cyst. *Internal Medicine*. 2012;51(4):391-3. Available from: [doi:10.2169/internalmedicine.51.6370](https://doi.org/10.2169/internalmedicine.51.6370)
- Alloubi I, Hamraoui S, Kamaoui I. Hydatid cyst of the pericardium: unusual mediastinal tumor. *Chest*. 2020;157(6):A184. Available from: [doi:10.1016/j.chest.2020.05.207](https://doi.org/10.1016/j.chest.2020.05.207)
- Allouch M, Ahmed HB, Gloulou F, Moncef H. Sudden death due to an unrecognized cardiac hydatid cyst. *Internal Medicine*. 2011;50(18):2051-2. Available from: [doi:10.2169/internalmedicine.50.5813](https://doi.org/10.2169/internalmedicine.50.5813)
- Carmona P, Alonso J, Aparicio S, Zarragoikotxea I, Ibañez F, Argente P. Cardiac hydatid disease: an uncommon cause of cardiac tumors. *Journal of Cardiothoracic and Vascular Anesthesia*. 2017;31(2):675-7. Available from: [doi:10.1053/j.jvca.2016.04.016](https://doi.org/10.1053/j.jvca.2016.04.016)
- Antonovic J, Rösch J. Angiographic Approach to Study of Human Cardiac Echinococcosis: Report of a Case. *Radiology*. 1972;103(2):281-2. Available from: [doi:10.1148/103.2.281](https://doi.org/10.1148/103.2.281)
- Atilgan D, Kudat H, Tükek T, Özcan M, Yildirim OB, Elmaci TT, et al. Role of transesophageal echocardiography in diagnosis and management of cardiac hydatid cyst: report of three cases and review of the literature. *Journal of the American Society of Echocardiography*. 2002;15(3):271-4. Available from: [doi:10.1067/mje.2002.120507](https://doi.org/10.1067/mje.2002.120507)
- Barbeteas J, Lambrou S, Aggeli C, Vyssoulis G, Frogoudaki A, Tsiamis E, et al. Cardiac hydatid cysts: echocardiographic findings. *Journal of Clinical Ultrasound*. 2005;33(4):201-5. Available from: [doi:10.1002/jcu.20108](https://doi.org/10.1002/jcu.20108)
- Behzadnia N, Hossein-Ahmadi Z, Sharif-Kashani B, Sheybani-Afshar F, Naghash-Zadeh F, Ansari-Aval Z, et al. Pericardial hydatid cyst in oblique sinus, obstructing all pulmonary veins: A rare presentation. *Tanaffos*. 2013;12(1):78-80. *doi:N/A*
- Bennis A, Bennani-Smires C, Chraïbi N. Imaging in cardiac echinococcosis. *Echocardiography*. 1997;14(5):455-7. Available from: [doi:10.1111/j.1540-8175.1997.tb00750.x](https://doi.org/10.1111/j.1540-8175.1997.tb00750.x)
- Madisson-Bernardo M, Bernardo D, Trad HS, Meneghelli U, Villanova M, Schmidt A. Intense Pericardial Involvement in Polycystic Echinococcosis Submitted to Successful Medical Treatment. *Circulation: Cardiovascular Imaging*. 2019;12(12):e009826. Available from: [doi:10.1161/circimaging.119.009826](https://doi.org/10.1161/circimaging.119.009826)
- Blanco M, Echevarria JR, Fernández-Gutiérrez M, Laguna G. Heart Failure for Superinfected Giant Pericardial hydatid cyst. *The Annals of Thoracic Surgery*. 2017;103(2):e197. Available from: [doi:10.1016/j.athoracsur.2016.09.039](https://doi.org/10.1016/j.athoracsur.2016.09.039)
- El Boussaadani B, Regragui H, Bouhdadi H, Wazaren H, Ajhoun I, Laaroussi M, et al. Primary cardiac hydatid cyst presenting with massive pericardial effusion: a case report. *The Egyptian Heart Journal*. 2020;72(1):1-4. Available from: [doi:10.1186/s43044-020-00085-x](https://doi.org/10.1186/s43044-020-00085-x)
- Bzikha R, Bouhmuou A, Messouak M. Cardiac hydatid cyst disease in a young patient. *Cirugía Cardiovascular*. 2021;28(5):290-2. Available from: [doi:10.1016/j.circv.2021.03.002](https://doi.org/10.1016/j.circv.2021.03.002)
- Cakici M, Cetin M, Ercan S, Davutoglu V. Isolated multiple invasive cardiac hydatid cyst. *Case Reports*. 2013;2013(1):1-2. Available from: [doi:10.1136/bcr-2013-010106](https://doi.org/10.1136/bcr-2013-010106)
- Cakir O, Sade R, Alper F. Radiological imaging of pericardial hydatid cyst. *Revista da Sociedade Brasileira de Medicina Tropical*. 2021;54(1):1. *doi:N/A*
- Ceyran H, Tasdemir K, Tezcaner T, Asgun F, Karahan OI, Emirogullari ON, et al. A rare cause of peripheral arterial embolism: ruptured cardiac hydatid cyst. *Vasa*. 2002;31(2):129-31. *doi:N/A*
- Cheng W. hydatid cysts in the pericardium-a new case and review of the literature. *The Thoracic and Cardiovascular Surgeon*. 1982;30(1):56-7. Available from: [doi:10.1055/s-2007-1022210](https://doi.org/10.1055/s-2007-1022210)
- Cimpoesu D, Stoica L, Paulet A, Petris A. A case of anaphylactic shock due to pericardial hydatid cyst. *Chest*. 2012;142(4):322A. Available from: [doi:10.1378/chest.1389659](https://doi.org/10.1378/chest.1389659)
- Dasbaksi K, Haldar S, Mukherjee K, Mukherjee P. A rare combination of hepatic and pericardial hydatid cyst and review of literature. *International journal of surgery case reports*. 2015;10(1):52-5. Available from: [doi:10.1016/j.ijscr.2015.02.052](https://doi.org/10.1016/j.ijscr.2015.02.052)
- Delgado FJ, Cabrero JB, González JM, Verdú EV, López-Cillero P. Isolated pericardial echinococcosis as a manifestation of hepatic hydatid disease. *The Lancet Infectious Diseases*. 2020;20(8):992. Available from: [doi:10.1016/S1473-3099\(19\)30485-2](https://doi.org/10.1016/S1473-3099(19)30485-2)
- Deutsch V, Kreisler B, Padeh B, Pausner YM. Echinococcosis of the heart diagnosed by cardioangiography. *The British Journal of*

- Radiology. 1969;42(499):540-3. Available from: [doi:10.1259/0007-1285-42-499-540](https://doi.org/10.1259/0007-1285-42-499-540)
38. Dodek A, DeMots Jr H, Antonovic JA, Hodam RP. Echinococcus of the heart: An unusual tumor of the heart and liver. *The American Journal of Cardiology*. 1972;30(3):293-7. Available from: [doi:10.1016/j.jcdr.2012.11.004](https://doi.org/10.1016/j.jcdr.2012.11.004)
 39. Dogra N, Puri GD, Kumar B. Isolated pericardial echinococcosis: Perioperative transesophageal echocardiographic evaluation. *Journal of Cardiovascular Disease Research*. 2013;4(2):149-51. Available from: [doi:10.1016/j.jcdr.2012.11.004](https://doi.org/10.1016/j.jcdr.2012.11.004)
 40. Elbeyli L, Kervancıoğlu R, Bayram M, Filiz A. Hydatid cysts with pulmonary and cardiac involvement. *Asian Cardiovascular and Thoracic Annals*. 1999;7(3):236-7. Available from: [doi:10.1177/02184923990700](https://doi.org/10.1177/02184923990700)
 41. Erol T, Altay H, Tarım E. A pericardial hydatid cyst and pregnancy. *Acta Cardiologica*. 2011 ;66(3):387-9. Available from: [doi:10.1080/AC.66.3.2114143](https://doi.org/10.1080/AC.66.3.2114143)
 42. Exadactylos NI, Kouskos GP, Tsoukas A. Echinococcal disease with a cardiac hydatid cyst masquerading as coronary heart disease. *International journal of cardiology*. 1994;43(1):105-6. Available from: [doi:10.1016/0167-5273\(94\)90101-5](https://doi.org/10.1016/0167-5273(94)90101-5)
 43. Zheng F, Wang X, Ma SF, Qiao J, Ilyar S. Surgical treatment of pericardial echinococcosis: report of eight cases. *Chinese Medical Journal*. 2013;126(3):591-2. Available from: [doi:10.3760/cma.j.issn.0366-6999.20121018](https://doi.org/10.3760/cma.j.issn.0366-6999.20121018)
 44. Fertin M, Mouquet F, Lallemand R, Gaxotte V, Decoene C, Larrue B, et al. Diagnosis, imaging, and treatment of an unusual cardiac hydatid cyst. *Cardiovascular Pathology*. 2006;15(6):356-8. Available from: [doi:10.1016/j.carpath.2006.08.004](https://doi.org/10.1016/j.carpath.2006.08.004)
 45. Franquet T, Lecumberri F, Joly M. Hydatid heart disease. *The British Journal of Radiology*. 1984 ;57(674):171-3. Available from: [doi:10.1259/0007-1285-57-674-171](https://doi.org/10.1259/0007-1285-57-674-171)
 46. Fortunato G, Battellini R, Marenchino R, Posatini R, Domenech A, Kotowicz V. How to remove multiple mediastinal and pericardial hydatid cysts. *Multimedia Manual of Cardiothoracic Surgery: MMCTS*. 2019;2019(1):1. Available from: [doi:10.1510/mmcts.2019.026](https://doi.org/10.1510/mmcts.2019.026)
 47. Gerber BL, Pasquet A, El Khoury G, Verhelst R, Vanoverschelde JL, Watremez C, et al. Echinococcosis of the heart and ascending aorta. *Circulation*. 2012;125(1):185-7. Available from: [doi:10.1161/CIRCULATIONAHA.111.043893](https://doi.org/10.1161/CIRCULATIONAHA.111.043893)
 48. Girit S, Polatoğlu E, Şenol E, Ceyran H, Kökten ŞÇ. Pericardial hydatid cyst and tuberculosis co-existence. *Turkish Journal of Thoracic and Cardiovascular Surgery*. 2018;26(2):312-15. Available from: [doi:10.5606/tgkdc.dergisi.2018.14909](https://doi.org/10.5606/tgkdc.dergisi.2018.14909)
 49. Gibson DS. Cardiac hydatid cysts. *Thorax*. 1964;19(2):151-8. Available from: [doi:10.1136/thx.19.2.151](https://doi.org/10.1136/thx.19.2.151)
 50. Perez-Gomez F, Duran H, Tamames S, Perrote JL, Blanes A. Cardiac echinococcosis: clinical picture and complications. *British Heart Journal*. 1973;35(12):1326-31. Available from: [doi:10.1136/hrt.35.12.1326](https://doi.org/10.1136/hrt.35.12.1326)
 51. Guha A, Ranjan R, Saxena P, Mehta Y. A rare case of cardiac hydatid cyst. *Annals of Cardiac Anaesthesia*. 2021;24(4):470-2. Available from: [doi:10.4103/aca.ACA_42_20](https://doi.org/10.4103/aca.ACA_42_20)
 52. Gürlek A, Dagalp Z, Özyurda Ü. A case of multiple pericardial hydatid cysts. *International journal of cardiology*. 1992;36(3):366-8. Available from: [doi:10.1016/0167-5273\(92\)90310-Y](https://doi.org/10.1016/0167-5273(92)90310-Y)
 53. Hammel A, Bannas P, Henes FO. Superinfection of a Pericardial hydatid cyst Leading to Sepsis and Multi-Organ Failure. In *RöFo-Fortschritte auf dem Gebiet der Röntgenstrahlen und der bildgebenden Verfahren*. 2016;188(10):959-961. Available from: [doi:10.1055/s-0042-108341](https://doi.org/10.1055/s-0042-108341)
 54. Martín-Herrero F, Cruz I, Muñoz L. Hepatic hydatid cyst rupturing into pericardial cavity. *Heart*. 2006;92(10):1536. Available from: [doi:10.1136/hrt.2006.090456](https://doi.org/10.1136/hrt.2006.090456)
 55. Heye T, Lichtenberg A, Junghans T, Hosch W. Cardiac Manifestation of Cystic Echinococcosis: Comparison of Dual-Source Cardio-Computed Tomography and Cardiac Magnetic Resonance Imaging and Their Impact on Disease Management. *The American journal of tropical medicine and hygiene*. 2007;77(5):875-7. doi:N/A
 56. Ileri M, Hisar I, Atak R, Senen K, Aras D, Buyukasik N. A pericardial hydatid cyst masquerading as acute inferolateral myocardial infarction: a case report. *Angiology*. 2005;56(5):637-40. Available from: [doi:10.1177/000331970505060](https://doi.org/10.1177/000331970505060)
 57. Ilyas M, Dev G. Isolated pericardial hydatid: A rare presentation of hydatid disease. *The Egyptian Journal of Radiology and Nuclear Medicine*. 2017;48(4):873-5. Available from: [doi:10.1016/j.ejrnm.2017.08.007](https://doi.org/10.1016/j.ejrnm.2017.08.007)
 58. Inzirillo F, Giorgetta C, Ravalli E. Pericardial echinococcosis: Unusual presentation in a non-endemic region. *Asian Cardiovasc Thorac Ann*. 2014;22(9):1126-7. Available from: [doi:10.1177/021849231350](https://doi.org/10.1177/021849231350)
 59. Jamil F, Nanda NC, Thakur AC, Malhotra S, Agrawal DI, Reddy VV, et al. Echocardiographic detection of intramyocardial coronary obstruction produced by pericardial hydatid cyst. *Echocardiography-A Journal of Cardiovascular Ultrasound and Allied Techniques*. 1997;14(5):459-60. doi:N/A
 60. Karadede A, Alyan O, Sucu M, Karahan Z. Coronary narrowing secondary to compression by pericardial hydatid cyst. *International journal of cardiology*. 2008;123(2):204-7. Available from: [doi:10.1016/j.ijcard.2006.11.174](https://doi.org/10.1016/j.ijcard.2006.11.174)
 61. Karangelis D, Tagarakis GI, Tsantsaridou A, Tsilimings N. Computerized tomographic coronary angiography in diagnostics of cardiac echinococcosis. *Annals of Cardiac Anaesthesia*. 2011; 14(1):58. Available from: [doi:10.4103/0971-9784.74403](https://doi.org/10.4103/0971-9784.74403)
 62. Kardaras F, Kardara D, Tselikis D, Tsoukas A, Exadactylos N, Anagnostopoulou M, et al. Fifteen year surveillance of echinococcal heart disease from a referral hospital in Greece. *European heart journal*. 1996;17(8):1265-70. Available from: [doi:10.1093/oxfordjournals.eurheartj.a015045](https://doi.org/10.1093/oxfordjournals.eurheartj.a015045)
 63. Koçoğulları CU. An apical cardiac hydatid cyst. *Turkish Journal of Thoracic and Cardiovascular Surgery*. 2010;18(2):132-34. doi:N/A
 64. Kosar F, Aksoy Y, Sahin I, Erdil N. Pericardial hydatid cyst mimicking acute coronary syndrome. *Texas Heart Institute Journal/from the Texas Heart Institute of St. Luke's Episcopal Hospital, Texas Children's Hospital*. 2005;32(4):570-2. doi:N/A
 65. Kosecik M, Karaoglanoglu M, Yamak B. Pericardial hydatid cyst presenting with cardiac tamponade. *Canadian Journal of Cardiology*. 2006;22(2):145-7. Available from: [doi:10.1016/S0828-282X\(06\)70254-9](https://doi.org/10.1016/S0828-282X(06)70254-9)
 66. Kotoulas GK, Magoufis GL, Gouliamos AD, Athanassopoulou AK, Roussakis AC, Koulocheri DP, et al. Evaluation of hydatid disease of the heart with magnetic resonance imaging. *Cardiovascular and interventional radiology*. 1996;19(3):187-9. Available from: [doi:10.1007/BF02577618](https://doi.org/10.1007/BF02577618)
 67. Vikas K, Parveen G, Shweta A, Subhadeep S, Amitesh G, Rupak S. A rare case of both mediastinal and pericardial hydatid cysts presenting as cardiomegaly. *Indian Journal of Chest Diseases and Allied Sciences*. 2019;61(2):87-9. doi:N/A
 68. Kumar A, Ballal P, Nagamani AC, Sheriff SA. Surgical excision of an epicardial ventricular hydatid cyst. *Asian Cardiovascular and Thoracic Annals*. 2020;28(5):273-5. Available from: [doi:10.1177/021849232092](https://doi.org/10.1177/021849232092)
 69. SIDDHARTH AA, JHANWAR LP. Cardio-pericardial hydatid cyst. *ANTISEPTIC*. 2014;111(2):86-8. doi:N/A
 70. Maffei GR, Petrucci O, Carandina R, Leme Jr CA, Truffa M, Vieira R, et al. Cardiac echinococcosis. *Circulation*. 2000;101(11):1352-4. Available from: [doi:10.1161/01.CIR.101.11.1352](https://doi.org/10.1161/01.CIR.101.11.1352)
 71. Marci M, Ajello A, Finazzo F, Violante F, Pizzuto A, Battaglia A, et al. Cardiac echinococcus complicated by ventricular tachycardia. *Echocardiography*. 2001;18(7):613-5. Available from: [doi:10.1046/j.1540-8175.2001.00613.x](https://doi.org/10.1046/j.1540-8175.2001.00613.x)
 72. Marouf R, Alloubi I. hydatid cyst of the pericardium mimicking a right atrial myxoma. *Indian Journal of Thoracic and Cardiovascular Surgery*. 2019;35(3):502-6. Available from: [doi:10.1007/s12055-019-00797-z](https://doi.org/10.1007/s12055-019-00797-z)
 73. Diaz-Menéndez M, Pérez-Molina JA, Norman FF, Perez-Ayala A, Monge-Maillo B, Fuertes PZ, et al. Management and outcome of cardiac and endovascular cystic echinococcosis. *PLoS neglected tropical diseases*. 2012;6(1): e1437-15. Available from: [doi:10.1371/journal.pntd.0001437](https://doi.org/10.1371/journal.pntd.0001437)
 74. Mestres CA, Toshani A, Hemdan A, Alewa AM, Bernal JM. Hydatid pericardial tamponade: a grape soup. *The Lancet*. 2011;377(9780):1862. Available from: [doi:10.1016/S0140-6736\(10\)61154-3](https://doi.org/10.1016/S0140-6736(10)61154-3)
 75. Moorthy N, Ananthkrishna R, Rajendran R, Gowda GS, Bhat SP, Nanjappa MC. Giant cardiac hydatid cyst: an uncommon cause of

- cardiomegaly. *Journal of the American College of Cardiology*. 2013;62(16): e145. Available from: [doi:10.1016/j.jacc.2013.04.103](https://doi.org/10.1016/j.jacc.2013.04.103)
76. Mouhsine A, Belkouch A, Roukhsai R, Fikri AE, Belyamani L, Mahfoudi M. Hydatid cyst of the pericardium: a case report. *Pan African Medical Journal*. 2014;19(1):1-5. *doi:N/A*
 77. Mughal MN, Mustafa AE, Almulla A, Mazhar R. Robot-assisted Excision of An Unusual Apical Pericardial hydatid cyst. In Qatar Foundation Annual Research Conference Proceedings. 2014;2014(1): HBPP0172. Available from: [doi:10.5339/qfarc.2014.HBPP0172](https://doi.org/10.5339/qfarc.2014.HBPP0172)
 78. Naoui H, Azelmat S, Lemkente Z, Semlali S, Iken M, El Fenni J, et al. Pericardial hydatid cyst in a Child: a case report. *International Cardiovascular Research Journal*. 2019;13(1):34-6. *doi:N/A*
 79. NARIN N, MEŞE T, ÜNAL N, PINARLI S, CANGAR Ş. Pericardial hydatid cyst with a fatal course. *Pediatrics International*. 1996;38(1):61-2. Available from: [doi:10.1111/j.1442-200X.1996.tb03437.x](https://doi.org/10.1111/j.1442-200X.1996.tb03437.x)
 80. Nasri S, Aichouni N, Lokman S, El Ouafi N, Kamaoui I, Skiker I. Cardiac hydatid cyst: 2 case reports. *Radiology Case Reports*. 2021;16(12):3829-33. Available from: [doi:10.1016/j.radcr.2021.09.013](https://doi.org/10.1016/j.radcr.2021.09.013)
 81. Nawaiseh K, Bkour B, Qaisi A, Maayah S, Anzeh RA. CARDIAC HC: A CASE REPORT. *Pakistan Heart Journal*. 2015;48(4):215-17. *doi:N/A*
 82. Nemes A, Geleijnse ML, van Geuns RJ, Caliskan K, Michels M, Soliman OI, et al. Evaluation of pericardial hydatid cysts by different echocardiographic imaging modalities. *The international journal of cardiovascular imaging*. 2006;22(5):647-51. Available from: [doi:10.1007/s10554-006-9089-4](https://doi.org/10.1007/s10554-006-9089-4)
 83. Noah MS, Hawas NE, Joharjy I, Abdel-Hafez M. Primary cardiac echinococcosis: report of two cases with review of the literature. *Annals of Tropical Medicine & Parasitology*. 1988;82(1):67-73. Available from: [doi:10.1080/00034983.1988.11812211](https://doi.org/10.1080/00034983.1988.11812211)
 84. Oliver JM, Sotillo JF, Dominguez FJ, Lopez de Sa E, Calvo L, Salvador A, et al. Two-dimensional echocardiographic features of echinococcosis of the heart and great blood vessels. Clinical and surgical implications. *Circulation*. 1988;78(2):327-37. Available from: [doi:10.1161/01.CIR.78.2.327](https://doi.org/10.1161/01.CIR.78.2.327)
 85. Oner T, Korun O, Celebi A. A cardiac hydatid cyst mimicking a pericardial tumour in a paediatric case. *Cardiology in the Young*. 2019;29(2):244-6. [doi:10.1017/S1047951118002032](https://doi.org/10.1017/S1047951118002032)
 86. Onursal E, Elmacı TT, Tireh E, Dindar A, Atılğan D, Özcan M. Surgical treatment of cardiac echinococcosis: report of eight cases. *Surgery today*. 2001;31(4):325-30. Available from: [doi:10.1007/s005950170153](https://doi.org/10.1007/s005950170153)
 87. Orahya AY, Al-modhaffer SS, Ahmed OF, Baram A, Kakamad F, Yaldo FF. Cardiac hydatid disease; misleading presentations, a case series. *International Journal of Surgery Open*. 2020; 22(1):1-5. Available from: [doi:10.1016/j.ijso.2019.11.006](https://doi.org/10.1016/j.ijso.2019.11.006)
 88. Ozates M, Sari I. A pericardial hydatid cyst extending to the left lobe of the liver: the diagnostic value of MRI. *Heart and vessels*. 2000;15(1):44-5. Available from: [doi:10.1007/s003800070047](https://doi.org/10.1007/s003800070047)
 89. Panayotov P, Boyadzhieva R, Kornovski V, Peychev Y, Panayotova D, Petrov V. Right ventricle hydatid cyst with a pericardial cavity involvement: a case report. *Scripta Scientifica Medica*. 2013 ;45(4):84-7. Available from: [doi:10.14748/ssm.v45i4.240](https://doi.org/10.14748/ssm.v45i4.240)
 90. Papo I, Ginsberg E, Albrecht M, Martinović N, Sokolić J. Surgical treatment of cardiac echinococcosis: report of nine cases. *Texas Heart Institute Journal*. 1982;9(1):3-9. *doi:N/A*
 91. Parihar AB, Maldhure BR. Pericardial hydatid cyst. *Lung India*. 2006;23(4):158-9. *doi:N/A*
 92. Vaidyanathan KR, Vaijyanath P, Betigeri A, Cherian KM. Left Ventricular Epicardial hydatid cyst compressing the left circumflex artery. *Journal of Cardiac Surgery*. 2009;24(4):483-4. Available from: [doi:10.1111/j.1540-8191.2008.00742.x](https://doi.org/10.1111/j.1540-8191.2008.00742.x)
 93. Rey M, Alfonso F, Torrecilla EG, McKenna WJ, Balaguer J, Alvarez L, et al. Diagnostic value of two-dimensional echocardiography in cardiac hydatid disease. *European heart journal*. 1991 ;12(12):1300-7. Available from: [doi:10.1093/eurheartj/12.12.1300](https://doi.org/10.1093/eurheartj/12.12.1300)
 94. Sachdeva V, Chawla K. Multiple pericardial hydatid cysts—a rare presentation. *Indian Journal of Thoracic and Cardiovascular Surgery*. 2011;27(2):109-10. Available from: [doi:10.1007/s12055-010-0074-0](https://doi.org/10.1007/s12055-010-0074-0)
 95. Sakarya ME, Irmak H, Etlik Ö, Evirgen Ö, Temizöz O, Sakarya N. MR findings in pericardial hydatid cyst. *The Tohoku Journal of Experimental Medicine*. 2003;199(3):181-5. Available from: [doi:10.1620/tjem.199.181](https://doi.org/10.1620/tjem.199.181)
 96. Salih OK, Çelik ŞK, Topcuoğlu MŞ, Kisacikoğlu B, Tokcan A. Surgical treatment of hydatid cysts of the heart: a report of 3 cases and a review of the literature. *Canadian journal of surgery*. 1998;41(4):321-7. *doi:N/A*
 97. Sahin S, Ozderya A, Uzun G, Sayin M. Living with a pericardial hydatid cyst for 50 years. *International Journal of the Cardiovascular Academy*. 2021;7(2):60-1. *doi:N/A*
 98. Simonsen L, Soerum C. Myocardial perfusion SPECT defects resulting from cystic echinococcosis in the pericardium. *Clinical nuclear medicine*. 2006;31(2):96-8. Available from: [doi:10.1097/01.rlu.0000196601.07608.56](https://doi.org/10.1097/01.rlu.0000196601.07608.56)
 99. Singhal M, Ramanathan S, Bahl A, Singh P. Isolated pericardial hydatid cyst. *Postgraduate medical journal*. 2011;87(1033):790. Available from: [doi:10.1136/postgradmedj-2011-130192](https://doi.org/10.1136/postgradmedj-2011-130192)
 100. Tellez G, Nojek C, Juffe A, Rufflanhas J, O'Connor F, Figuera D. Cardiac echinococcosis: report of 3 cases and review of the literature. *The Annals of Thoracic Surgery*. 1976;21(5):425-30. Available from: [doi:10.1016/S0003-4975\(10\)63892-1](https://doi.org/10.1016/S0003-4975(10)63892-1)
 101. Thapaliya P, Ali TA, Bhutta MM. Isolated pericardial cystic Echinococcosis: A rare clinical presentation. *Pakistan Journal of Medical Sciences*. 2022;38(3):770-2. Available from: [doi:10.12669/pjms.38.3.4965](https://doi.org/10.12669/pjms.38.3.4965)
 102. TÜKEK UD, Şeref Demiral UD, Atilgan D, Onursal E, Korkut F. Role of transesophageal echocardiography in diagnosis and management of cardiac hydatid cyst: Report of two cases and review of the literature. *Archives of the Turkish Society of Cardiology*. 2000;28(2):131-3. Available from: [doi:10.1067/mje.2002.120507](https://doi.org/10.1067/mje.2002.120507)
 103. Tufekcioglu O, Birincioglu CL, Arda K, Fansa I, Sartas A, Karahan M. Echocardiography findings in 16 cases of cardiac echinococcosis: proposal for a new classification system. *Journal of the American Society of Echocardiography*. 2007;20(7):895-904. Available from: [doi:10.1016/j.echo.2006.12.012](https://doi.org/10.1016/j.echo.2006.12.012)
 104. Uygur B, Ustabasioglu FE, Karakurt H, Akinci O, Celik O. An unusual cause of chest pain: an isolated huge cardiac hydatid cyst. *Journal of Clinical Ultrasound*. 2018;46(4):262-4. Available from: [doi:10.1002/jcu.22518](https://doi.org/10.1002/jcu.22518)
 105. Vural M, Sayin B, Pasaoglu L, Koparal S, Elverici E, Dede D. Isolated pericardial hydatid cyst in an asymptomatic patient: a remark on its radiologic diagnosis. *Clinical imaging*. 2007 Jan 1;31(1):37-9. Available from: [doi:10.1016/j.clinimag.2006.10.002](https://doi.org/10.1016/j.clinimag.2006.10.002)
 106. Vurdem ÜE, İnci MF, FAZLIOĞLU M, Taşdemir A, İmamoğlu H. Isolated pericardial hydatid cyst. *European Journal of General Medicine*. 2015;12(1):74-7. Available from: [doi:10.15197/sabad.1.12.14](https://doi.org/10.15197/sabad.1.12.14)
 107. Wadhawa V, Shah J, Doshi C, Ramani J, Lakhia K, Rathod D, et al. Surgical overview of cardiac echinococcosis: a rare entity. *Interactive cardiovascular and thoracic surgery*. 2018;27(2):191-7. Available from: [doi:10.1093/icvts/ivy053](https://doi.org/10.1093/icvts/ivy053)
 108. Ward TJ, Jacobi AH, Mendelson DS, Lento PA. AIRP best cases in radiologic-pathologic correlation: cardiac echinococcus infection. *RadioGraphics*. 2013;33(5):1413-8. Available from: [doi:10.1148/rq.335125209](https://doi.org/10.1148/rq.335125209)
 109. Yaliniz H, Tokcan A, Salih OK, Ulus T. Surgical treatment of cardiac hydatid disease: a report of 7 cases. *Texas Heart Institute Journal*. 2006;33(3):333. *doi:N/A*
 110. Yimamu R, Qing-Qing L, Wei-Min Z. Primary pericardial hydatid cyst in an asymptomatic butcher. *Cardiology in the Young*. 2021;31(3):479-81. Available from: [doi:10.1017/S1047951120004114](https://doi.org/10.1017/S1047951120004114)
 111. Muhialdeen AS, Ahmed JO, Baba HO, Abdullah IY, Hassan HA, Najjar KA, et al. Kscien's List; A New Strategy to Discourage Predatory Journals and Publishers (Second Version). *Barw Medical Journal*. 2023;1(1):14. Available from: [doi:10.58742/BMJ.V1I1.14](https://doi.org/10.58742/BMJ.V1I1.14)